

# Tróclea fémur



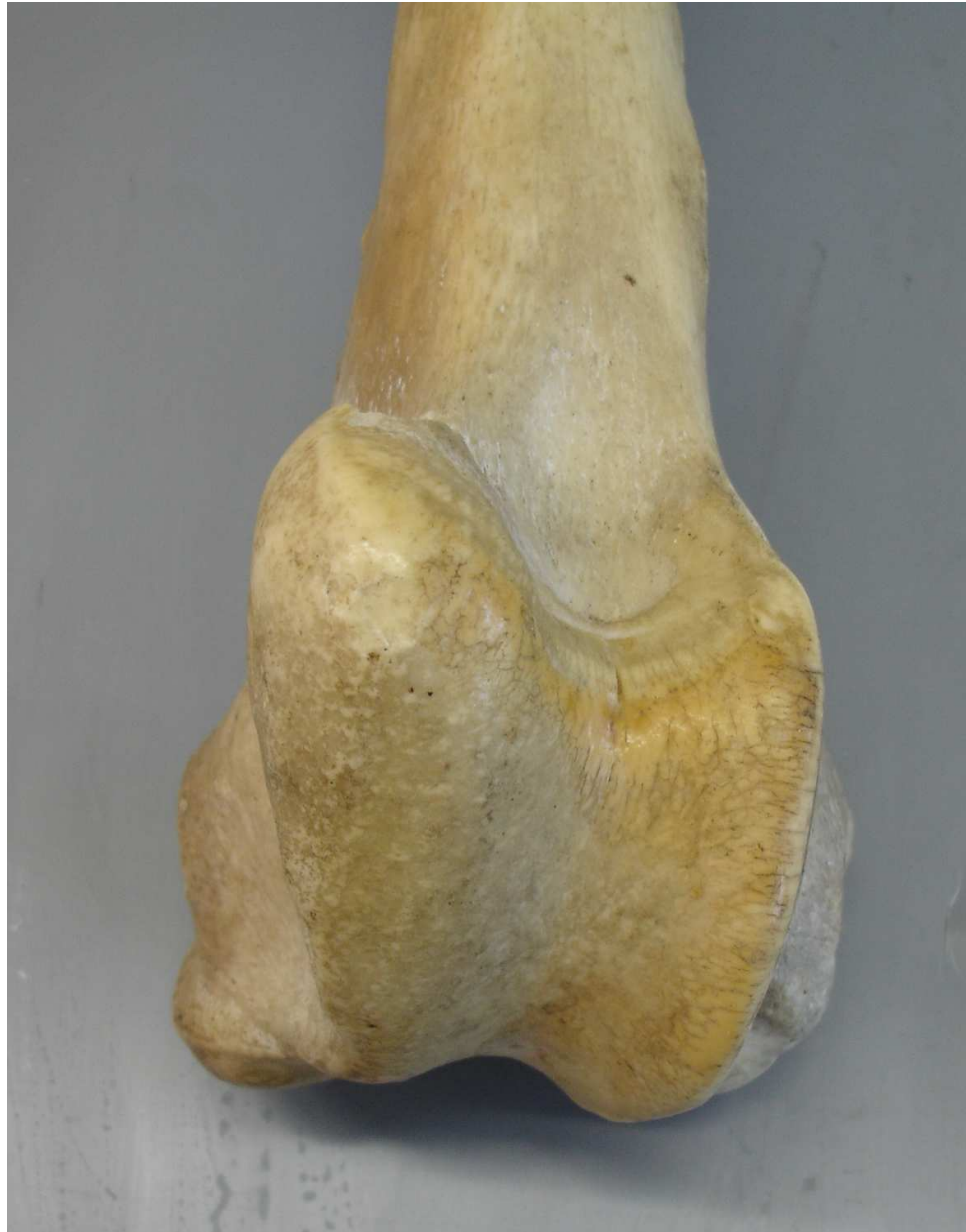

# Cóndilos fémur



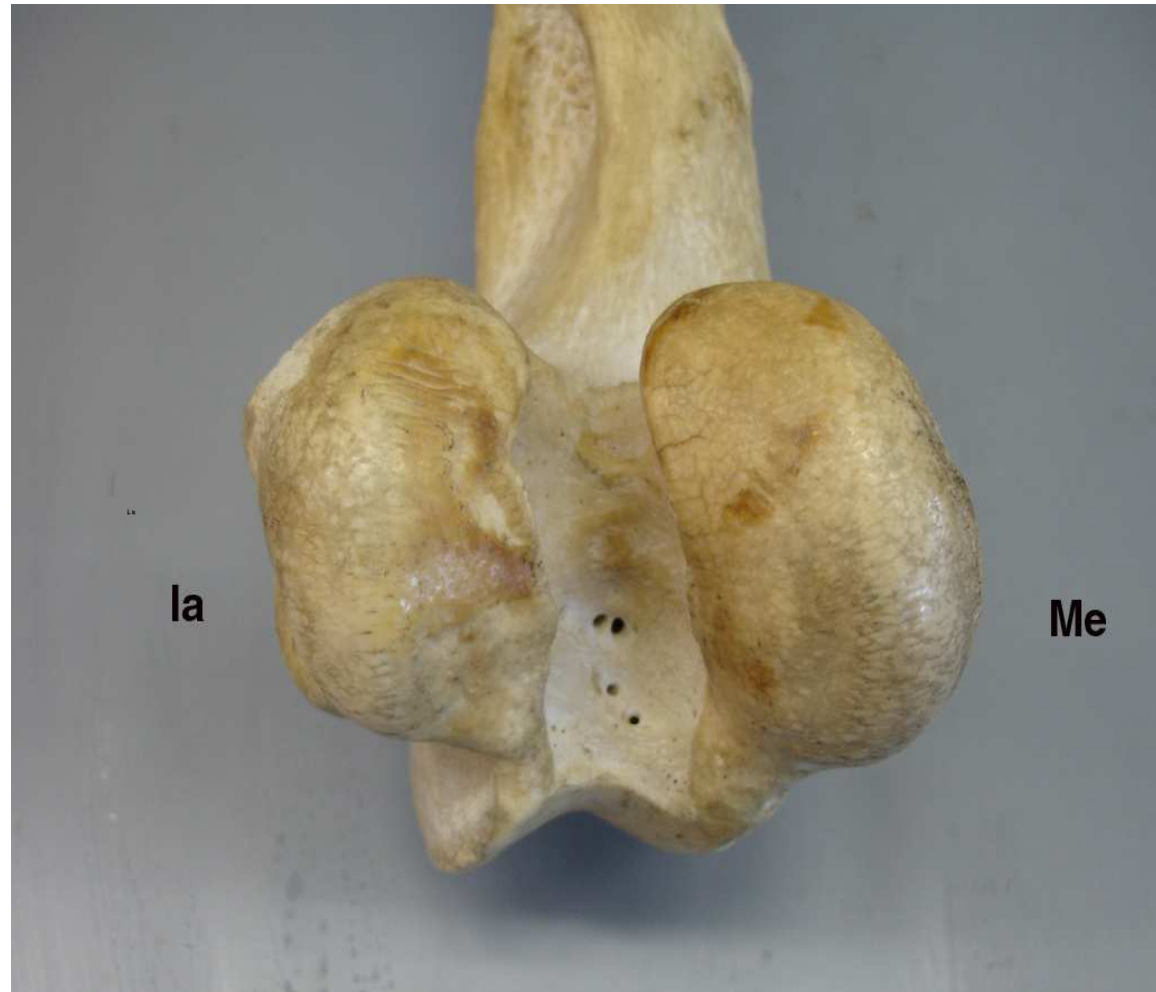

**Epífisis proximal  
de tibia**



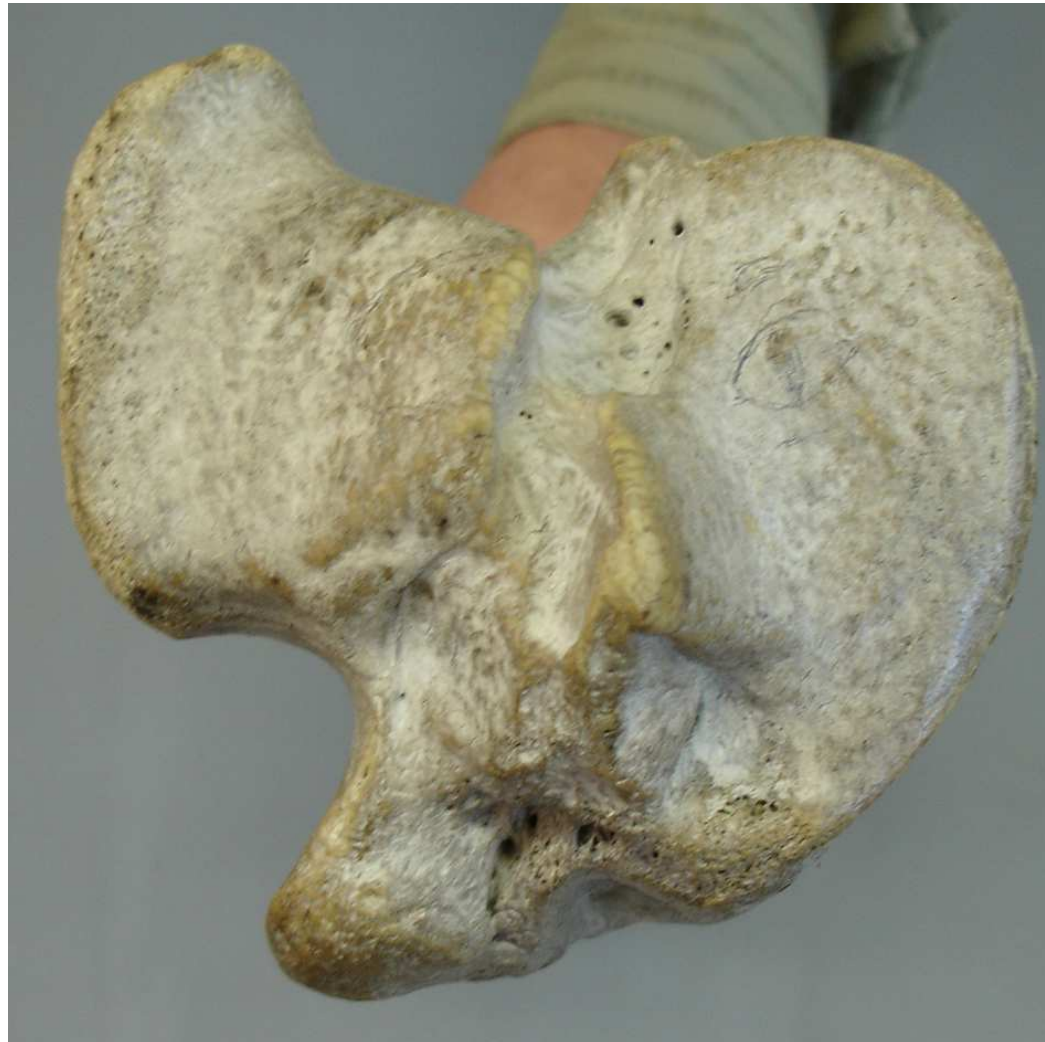

## Patela

**B, base**

**V, vértice**



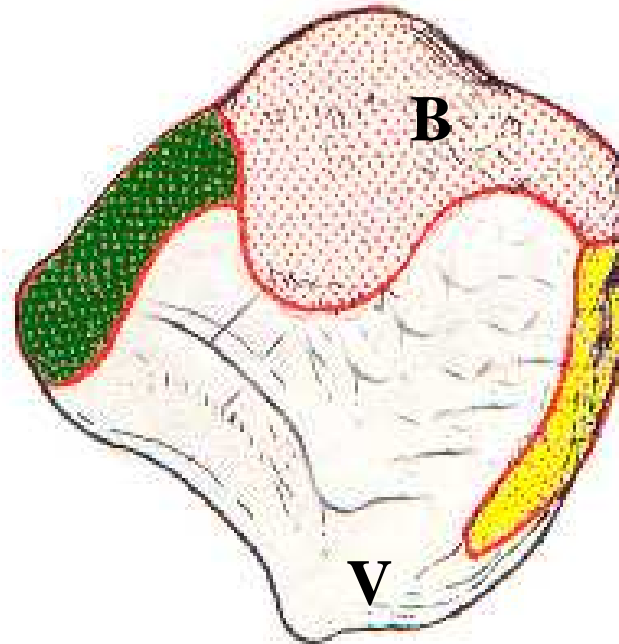

# Meniscos

## Lig transverso



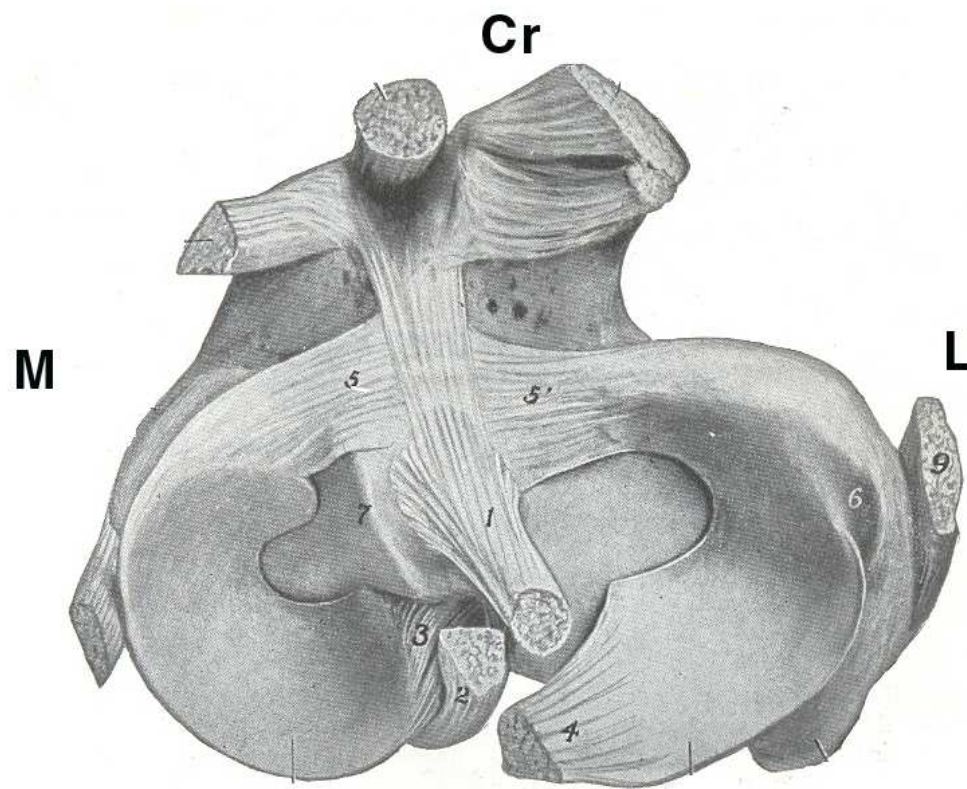

Collected from Anatomía de los animales domésticos. Sisson y Grossman. Salvat

# Lig fémoro patelar





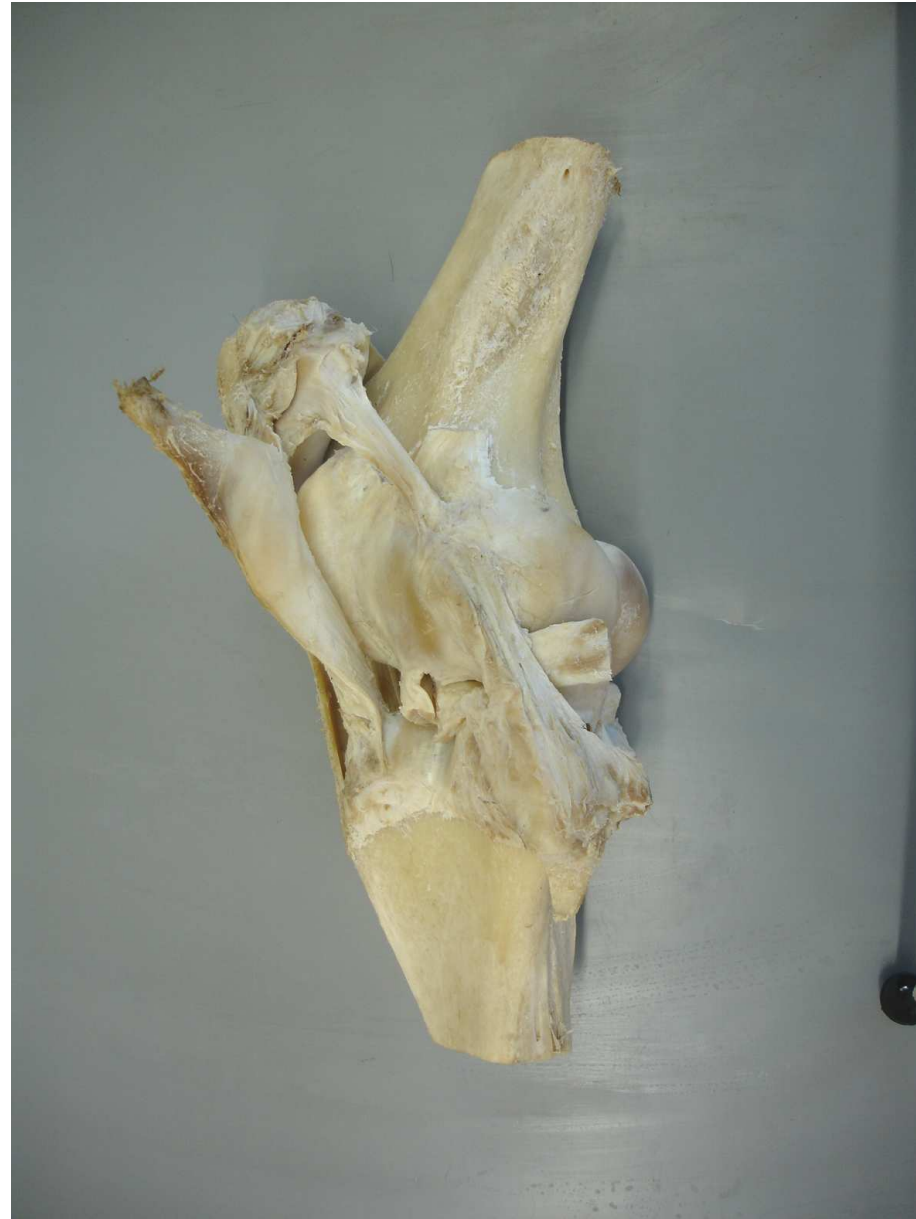

**Lig fémoro patelar  
y fémoro tibial**



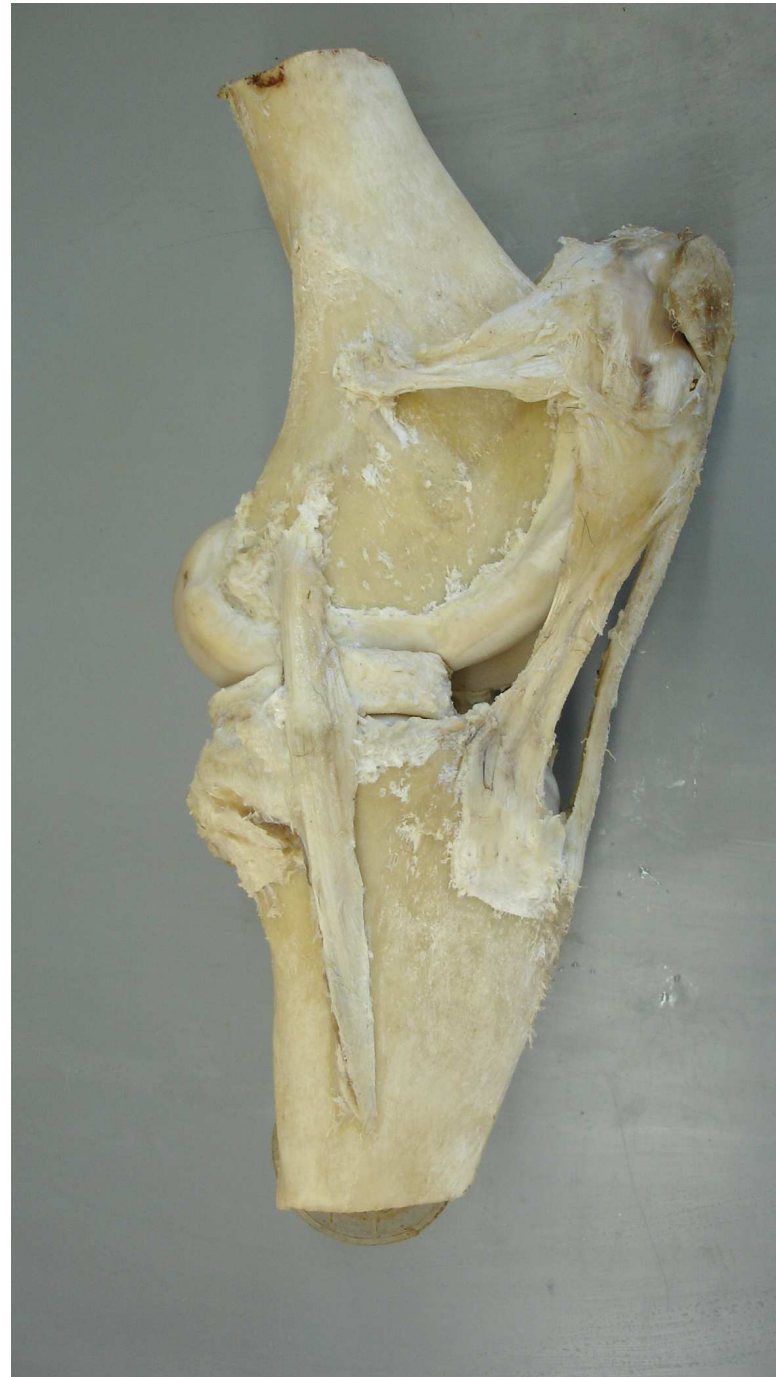

## **Vista plantar**

**\* Lig fémoro  
Meniscal**

**\* Lig cruzado  
caudal**





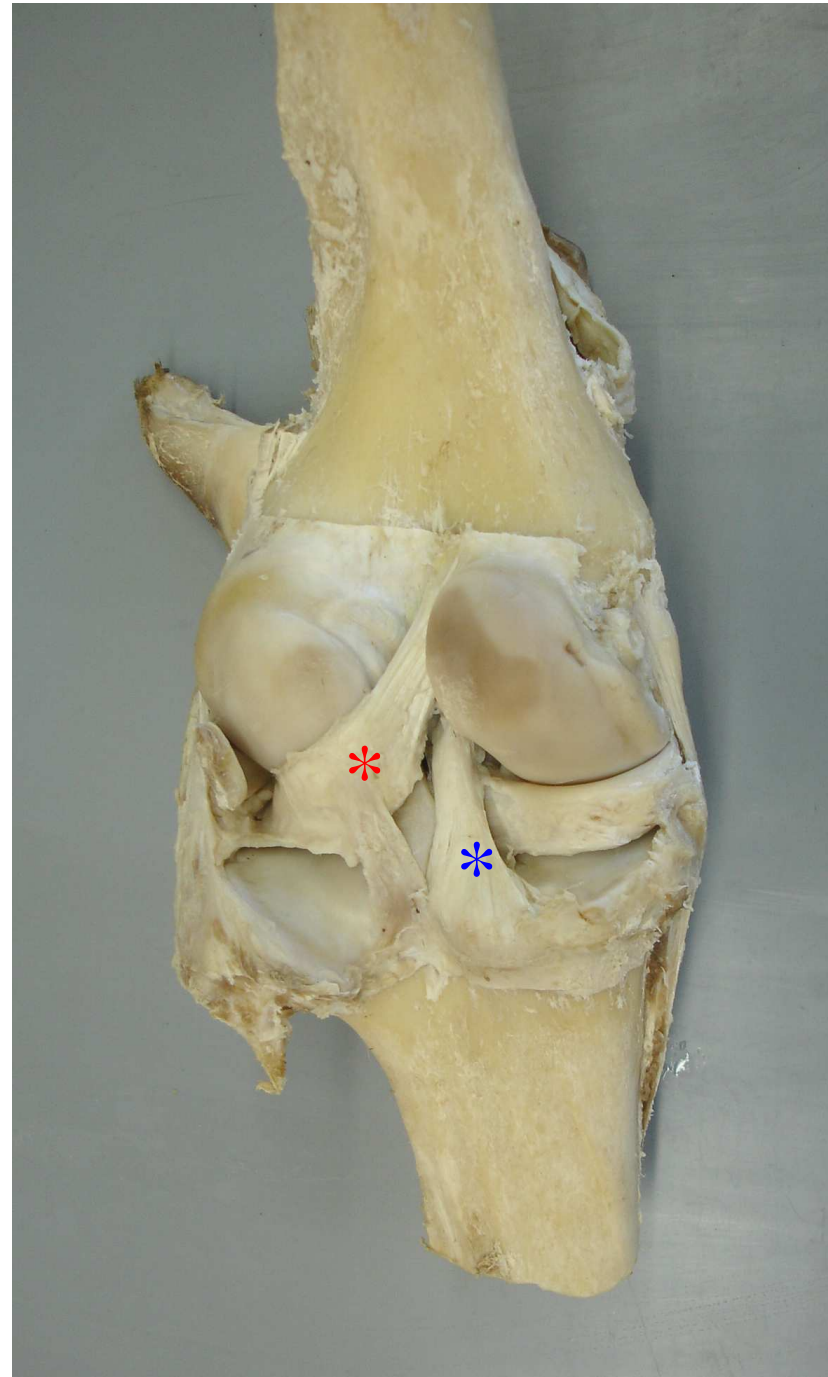

**Felino**  
**Lig cruzado craneal**  
**Lcc**

**Sesamoideo Se**



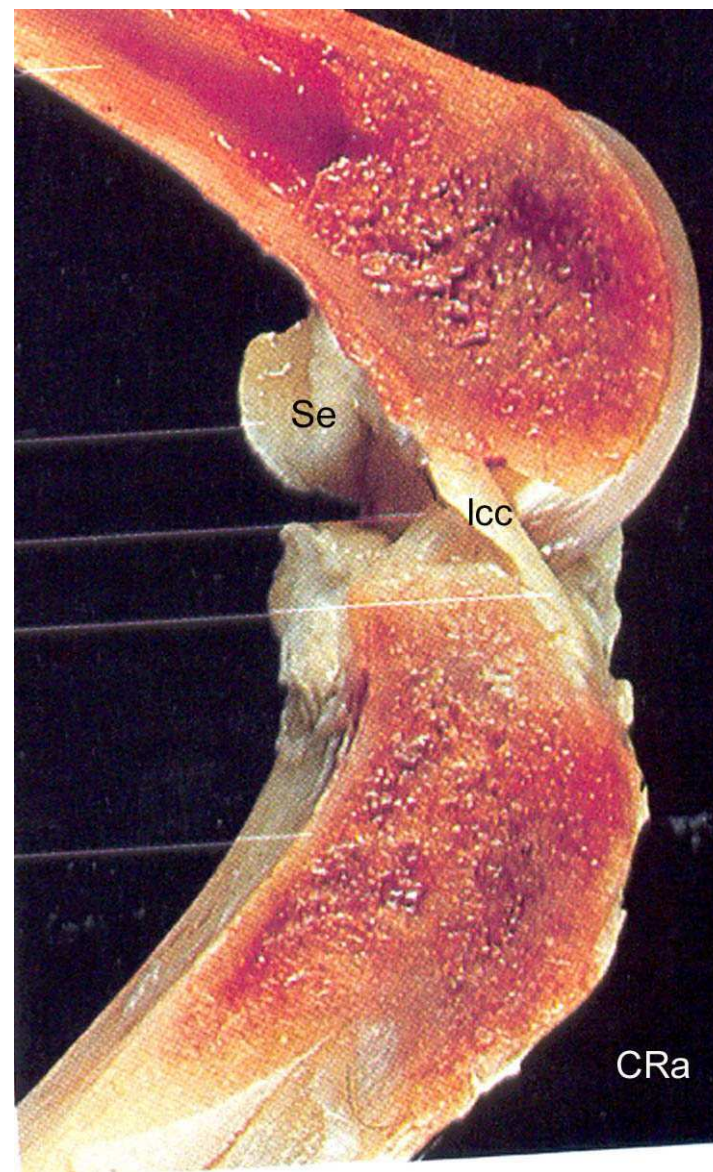

## **Lig patelar**

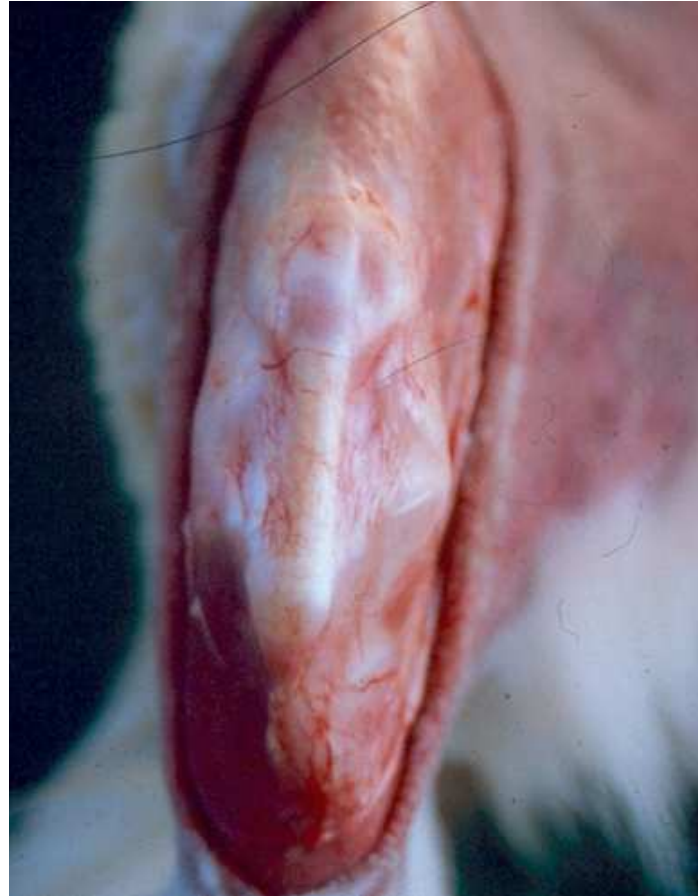

# Receso subcuadricipital



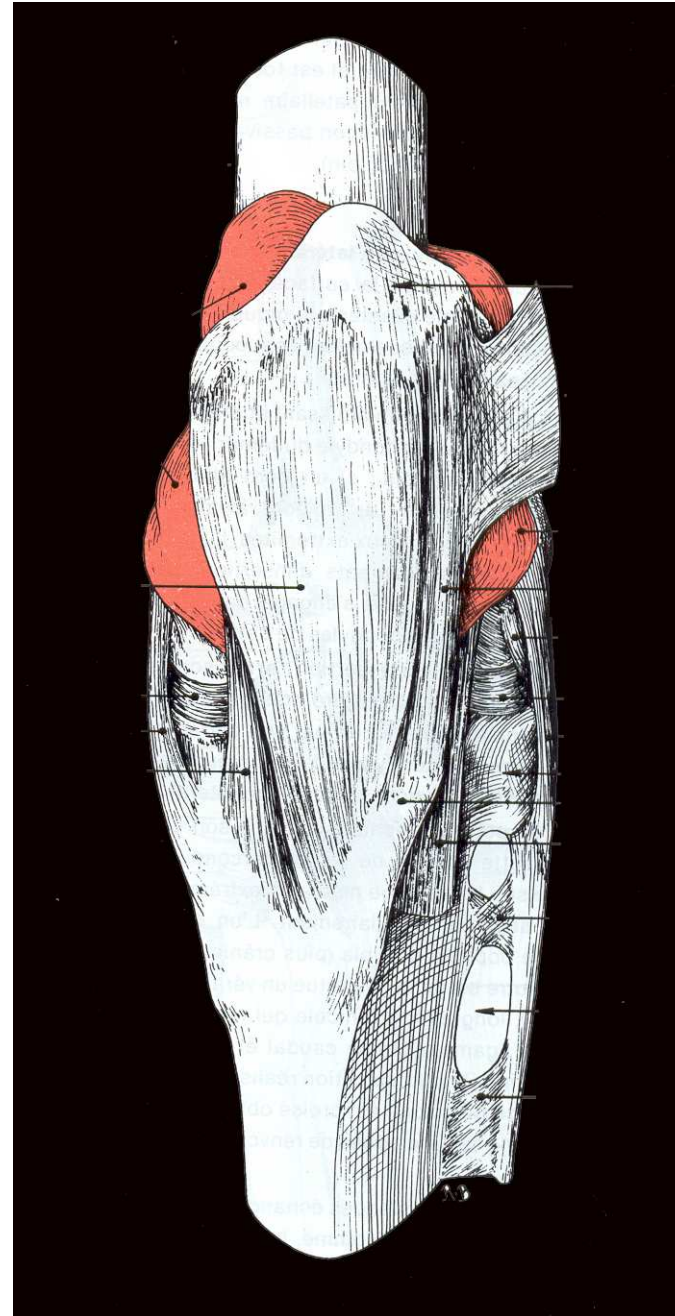

Collected from Anatomie Comparee. R Barone. Vigot. Paris

# Receso poplíteo



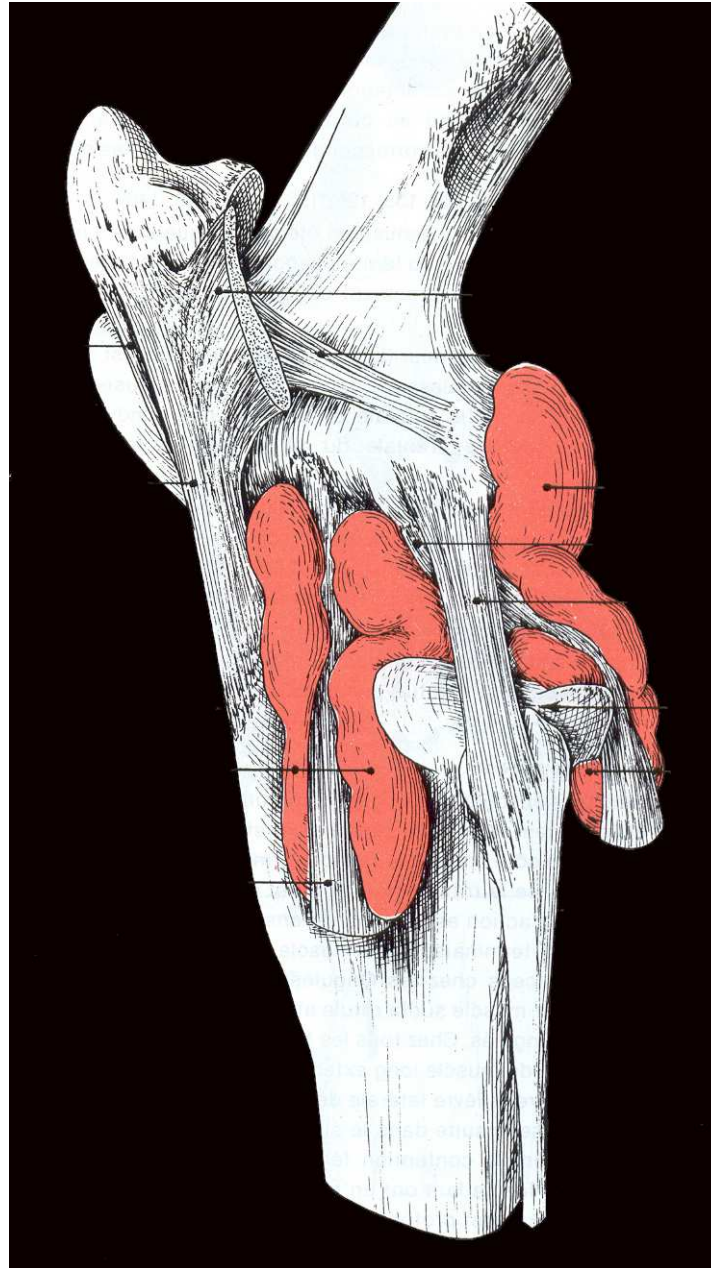

Collected from Anatomie Comparee. R Barone. Vigot. Paris



# Cuerpo adiposo

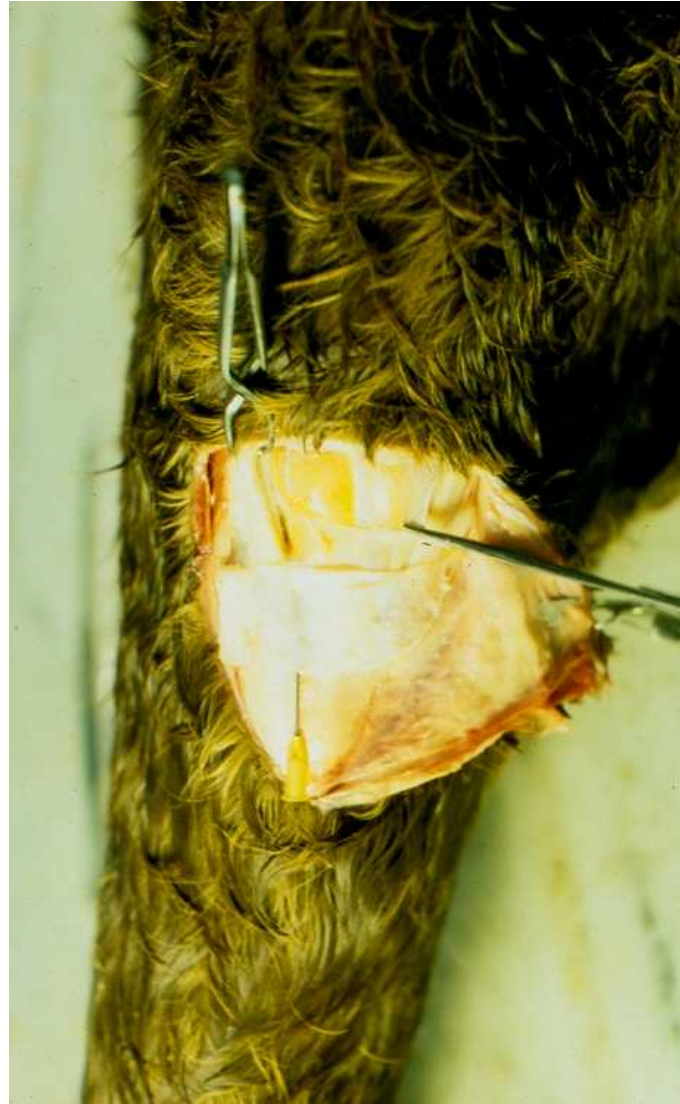

# **Acceso cavidad articular**

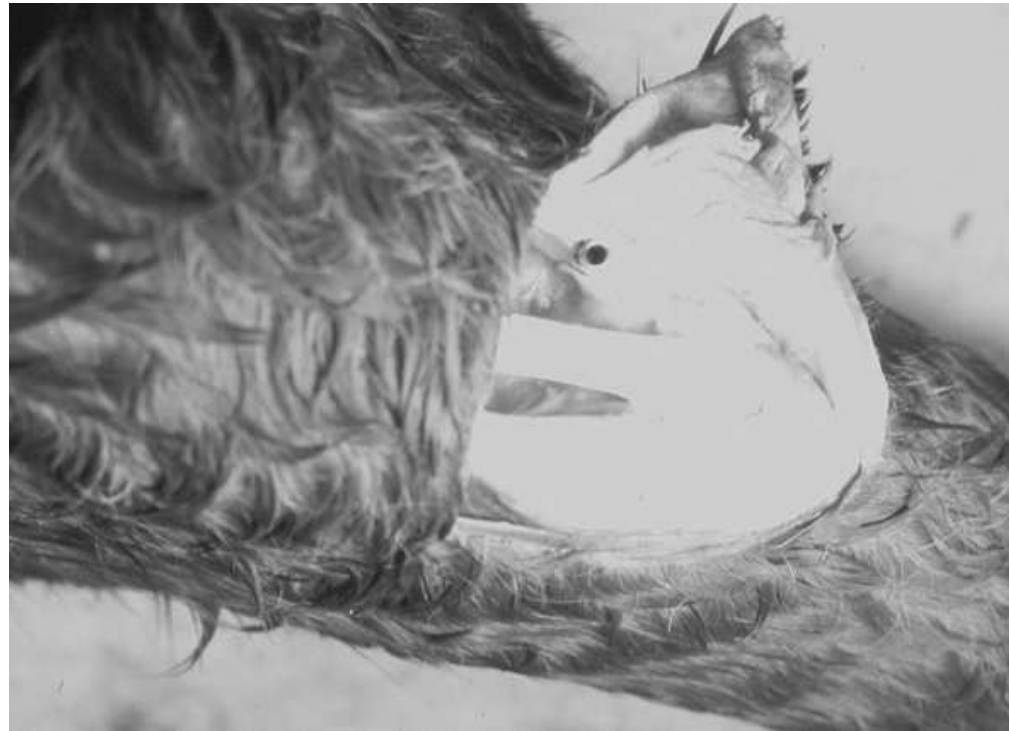

# Esquema de tarso óseo



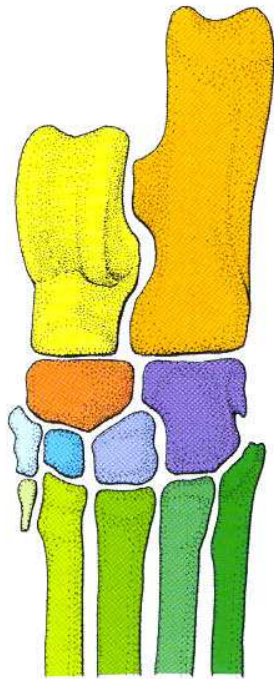

Perro



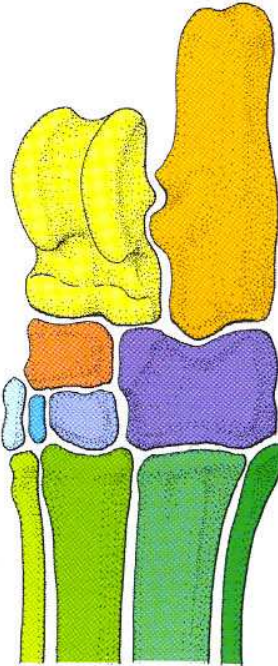

Cerdo



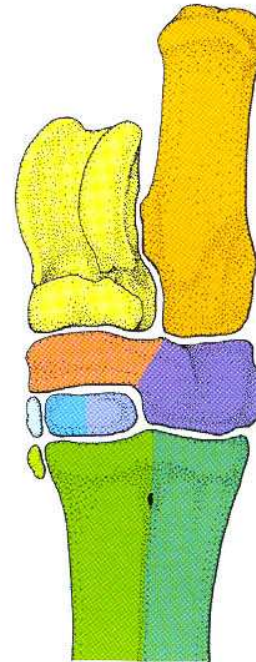

Bovino



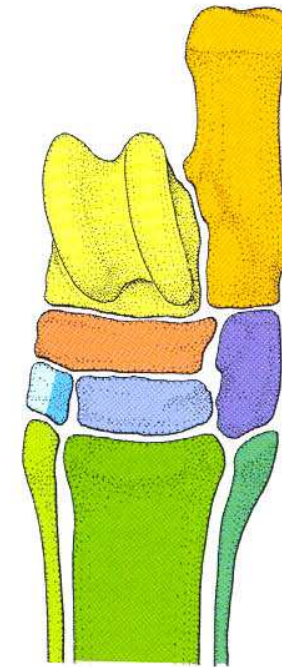

Caballo

- Astrágalo
- Calcáneo
- Hueso central del tarso

- Hueso tarsal I
- Hueso tarsal II
- Hueso tarsal III

- Hueso tarsal IV
- Hueso metatarsiano I
- Hueso metatarsiano II

- Hueso metatarsiano III
- Hueso metatarsiano IV
- Hueso metatarsiano V



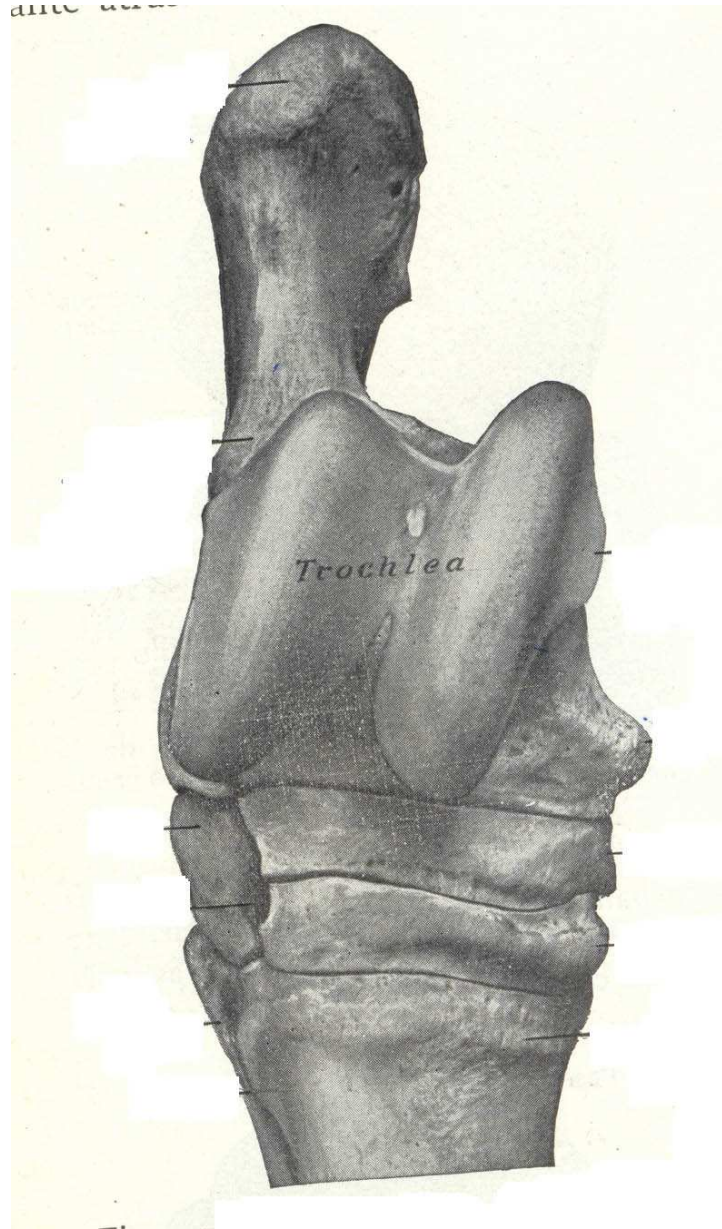

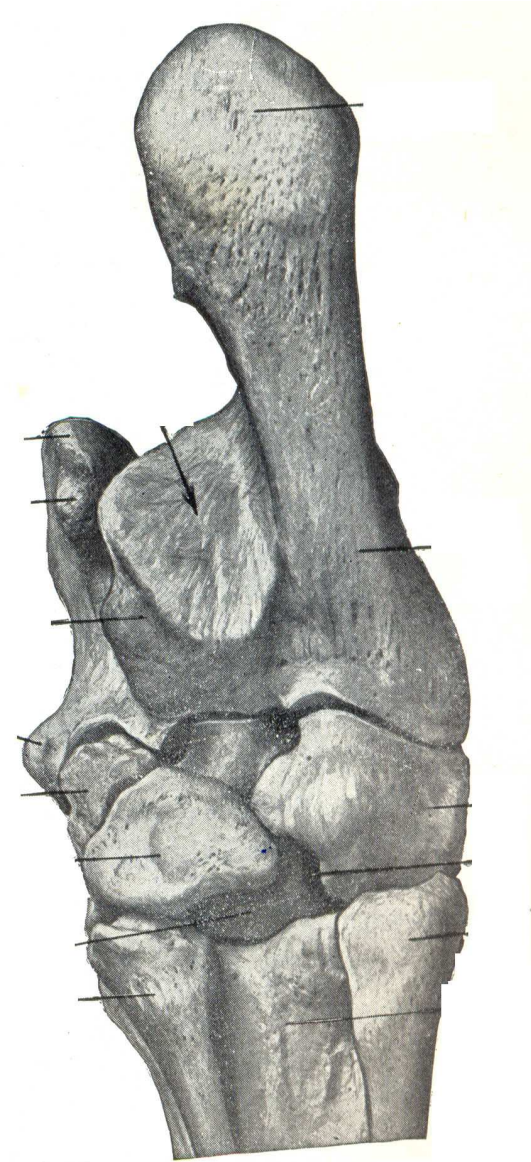

Collected from Anatomía de los animales domésticos. Sisson y Grossman. Salvat





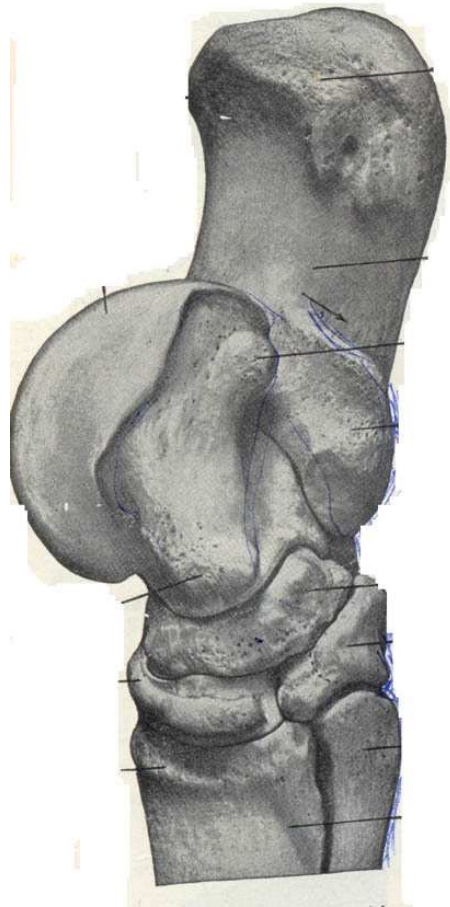

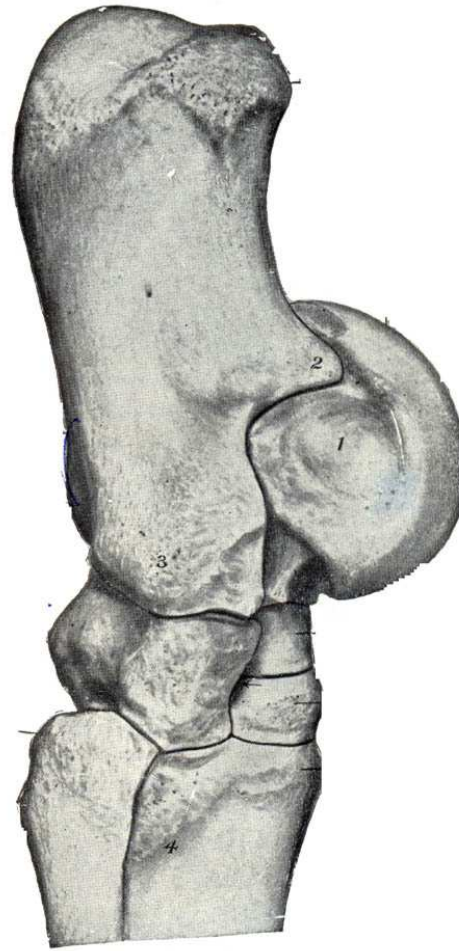

Collected from Anatomía de los animales domésticos. Sisson y Grossman. Salvat

# Lig colateral medial



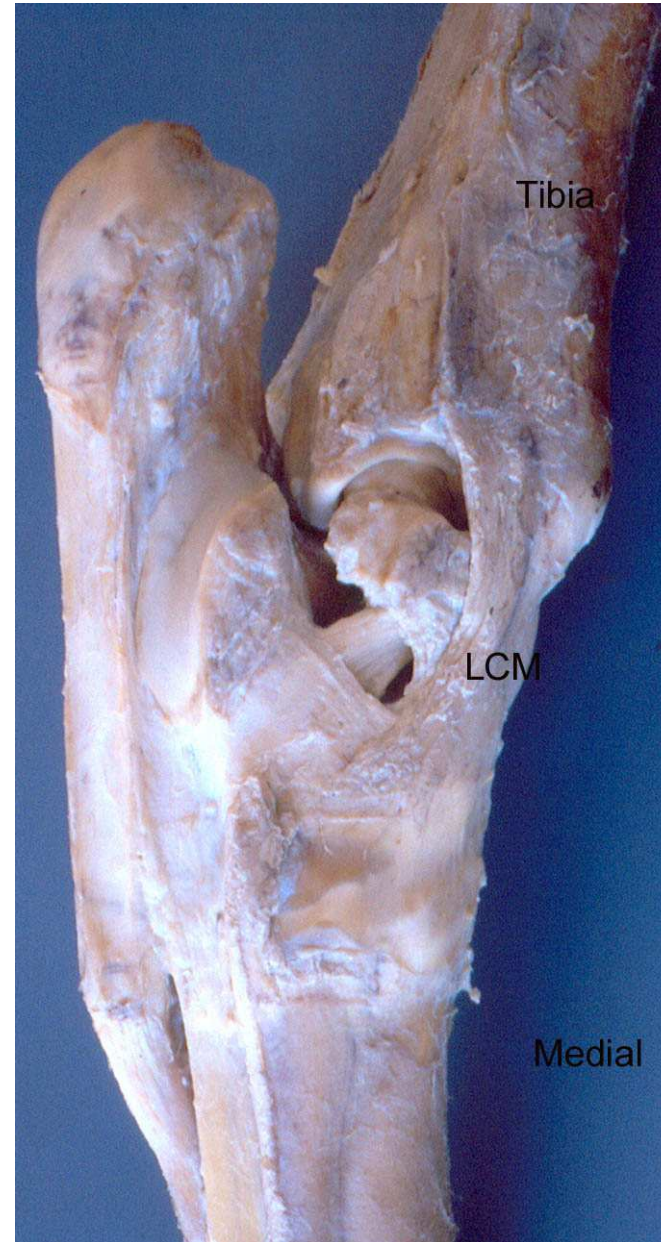

**Lig colateral medial  
LCM, parte superficial**

**\* Parte profunda**



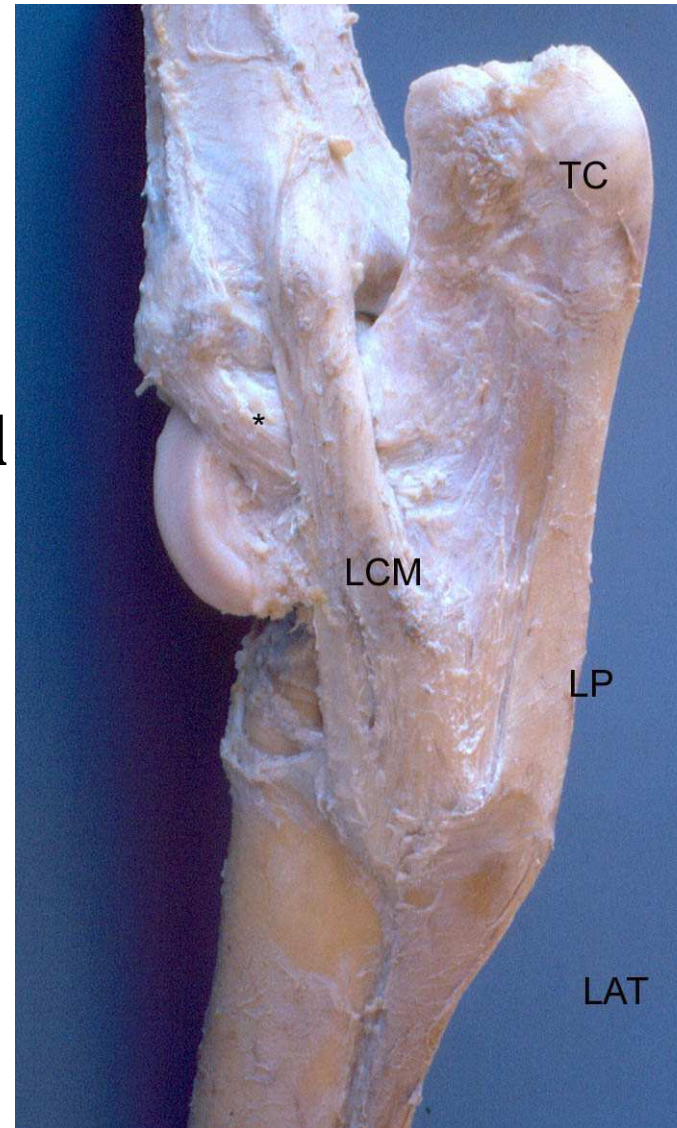

**1, 2 inserciones del  
Lig colateral parte  
profunda en astragalo  
y calcáneo**



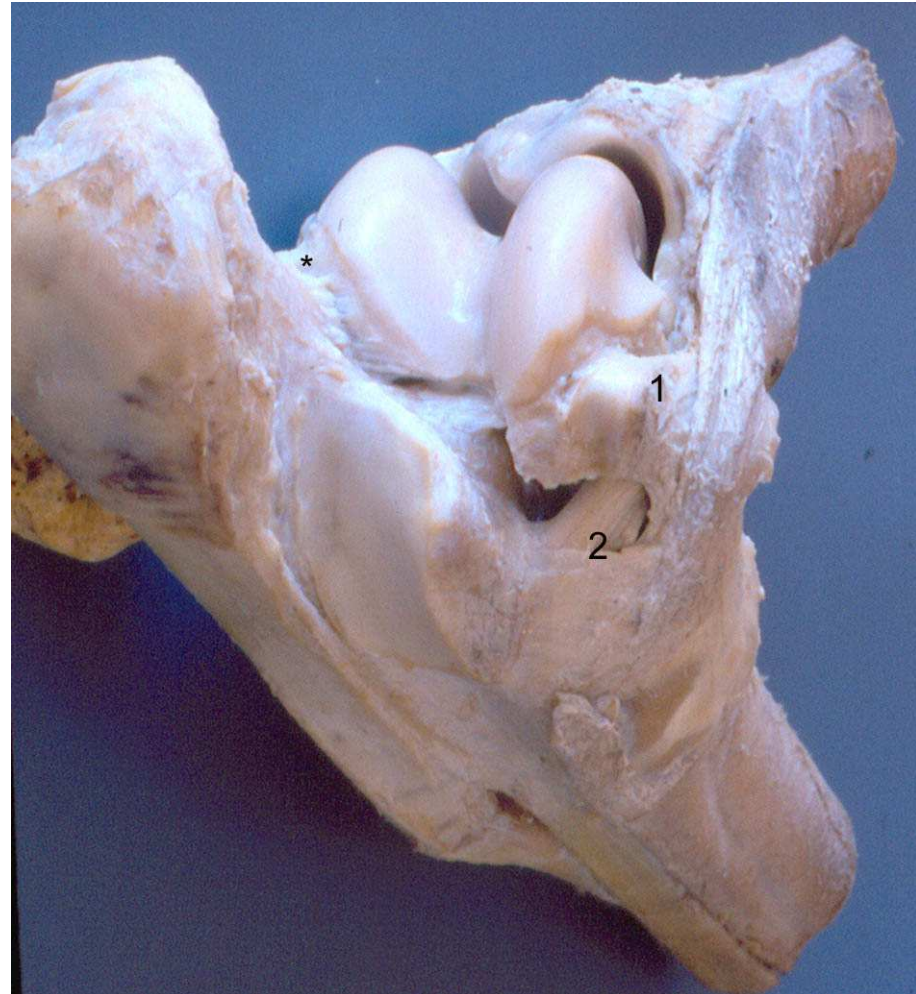

# Ligamentos interóseos



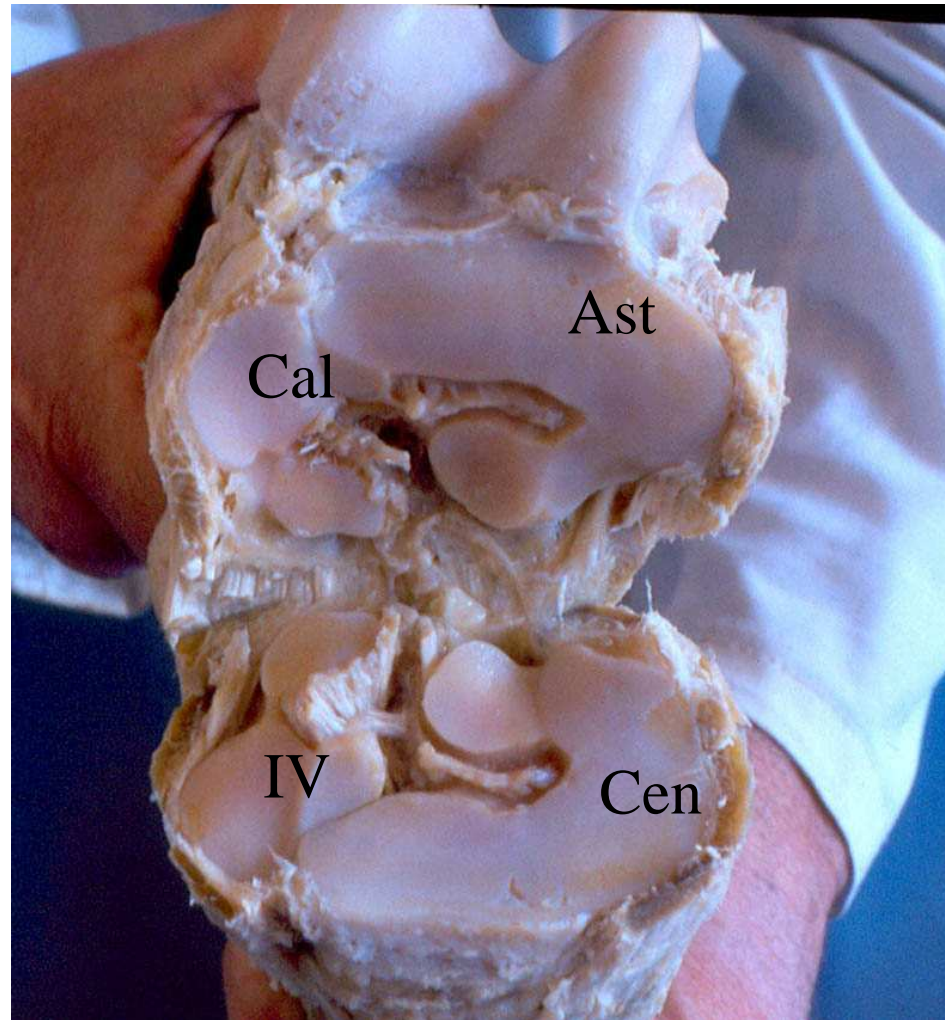

**Calcáneo**  
**Astrágalo**  
**Central**

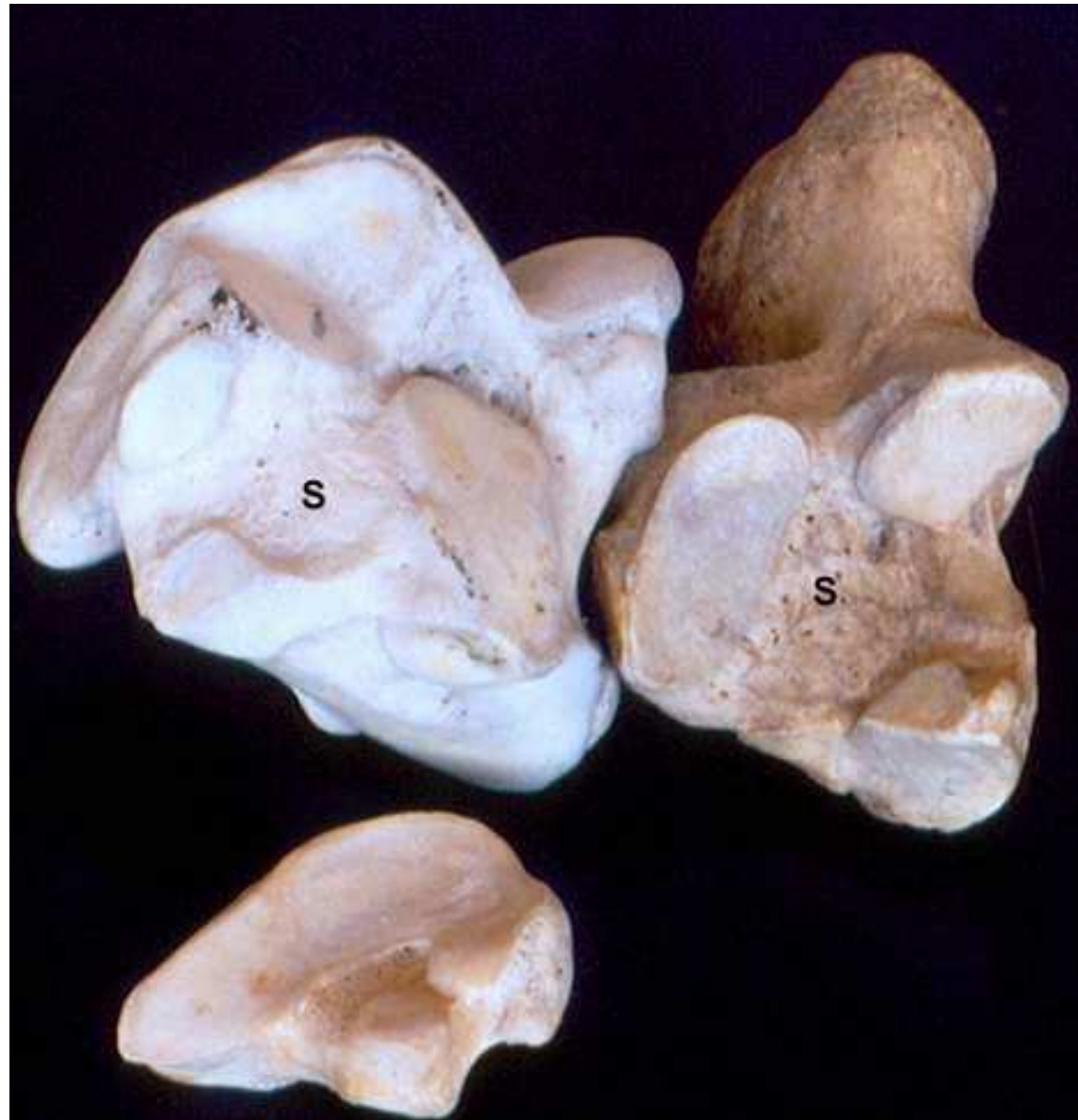

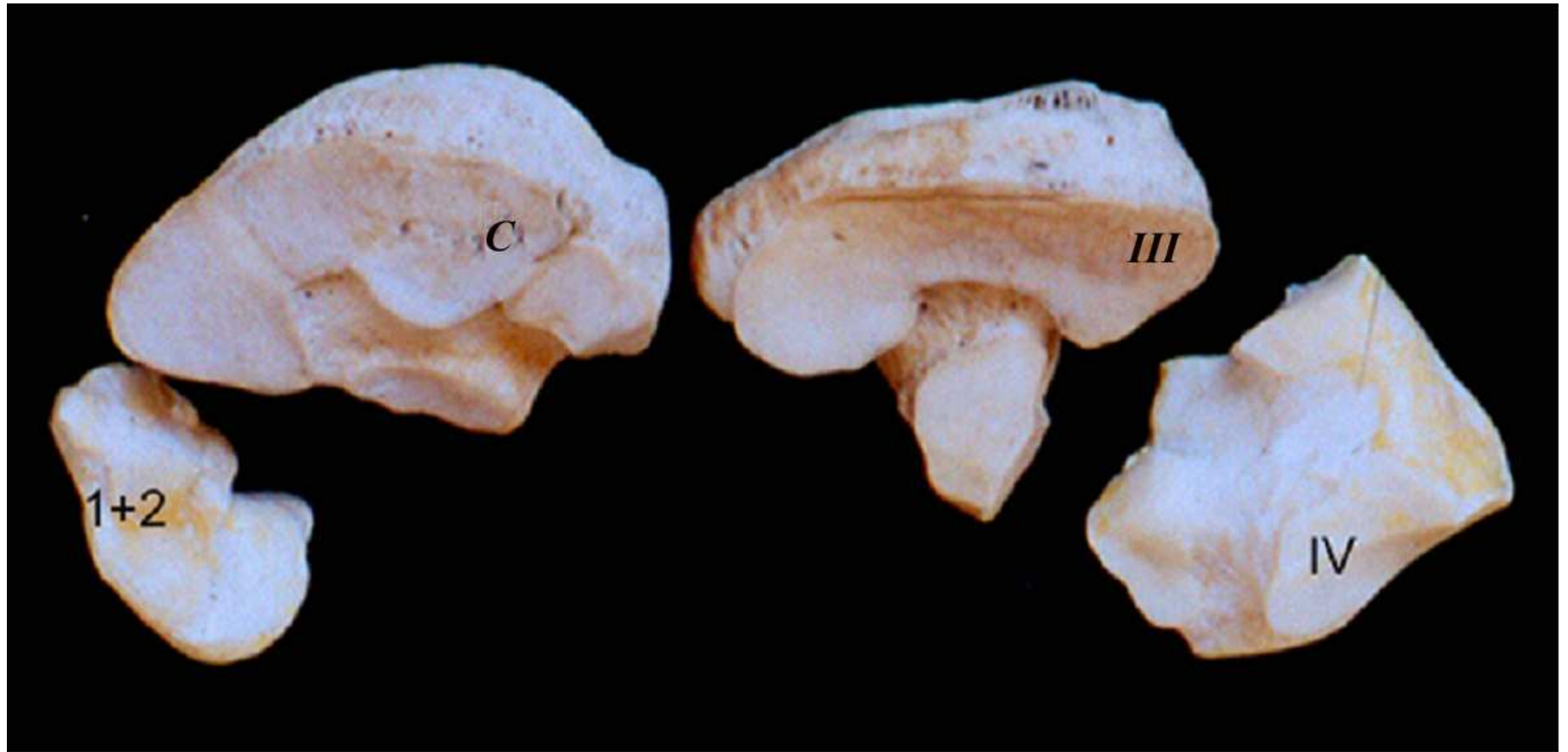

# Articulación nudo

- Superficies articulares



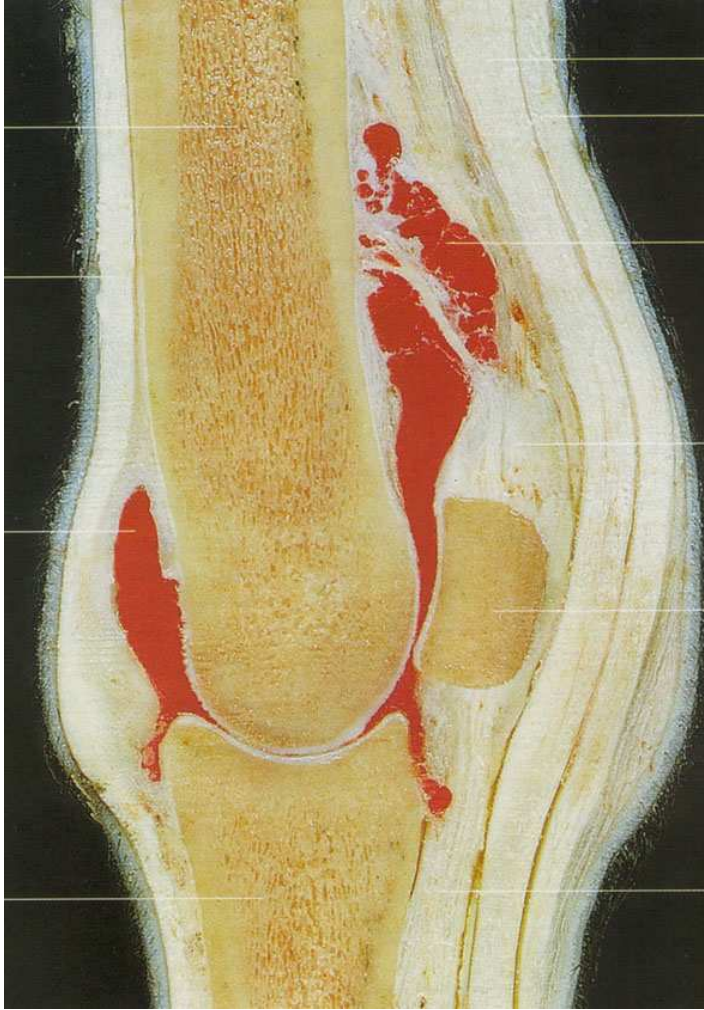

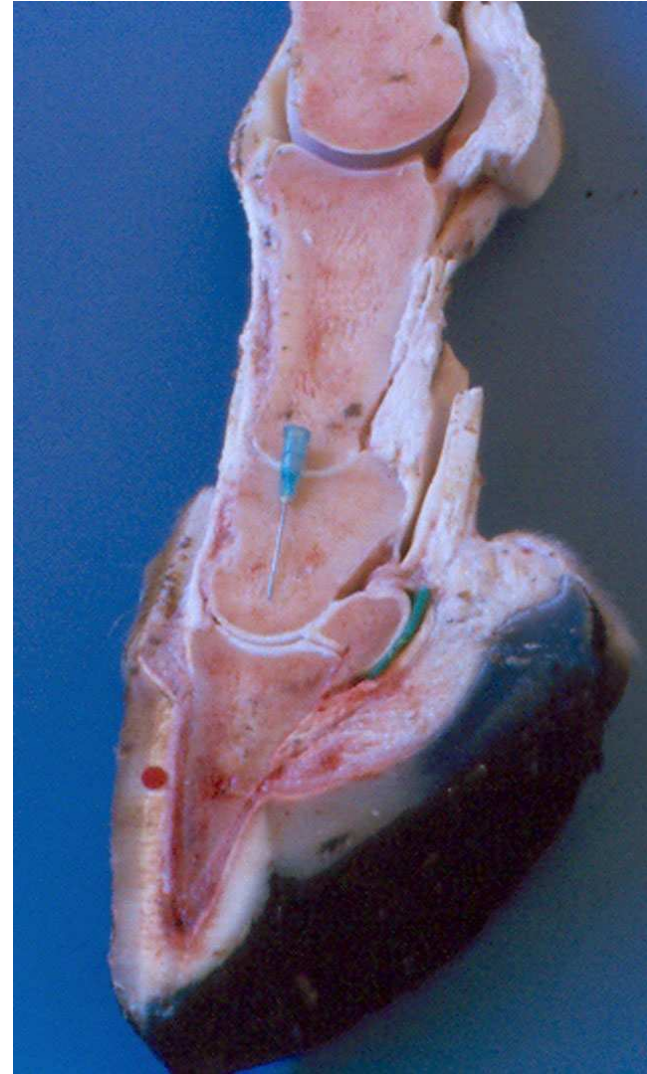

# Vista lateral

- Ligamentos colaterales



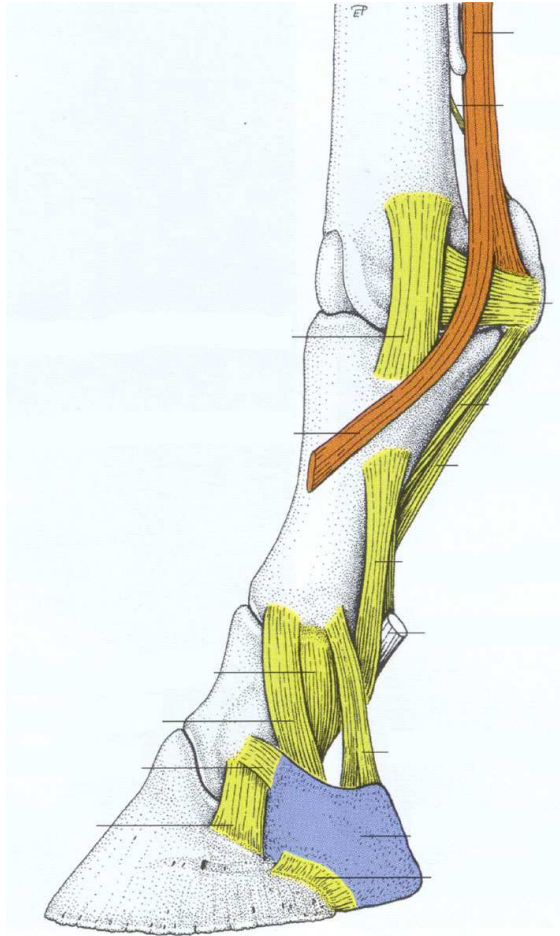

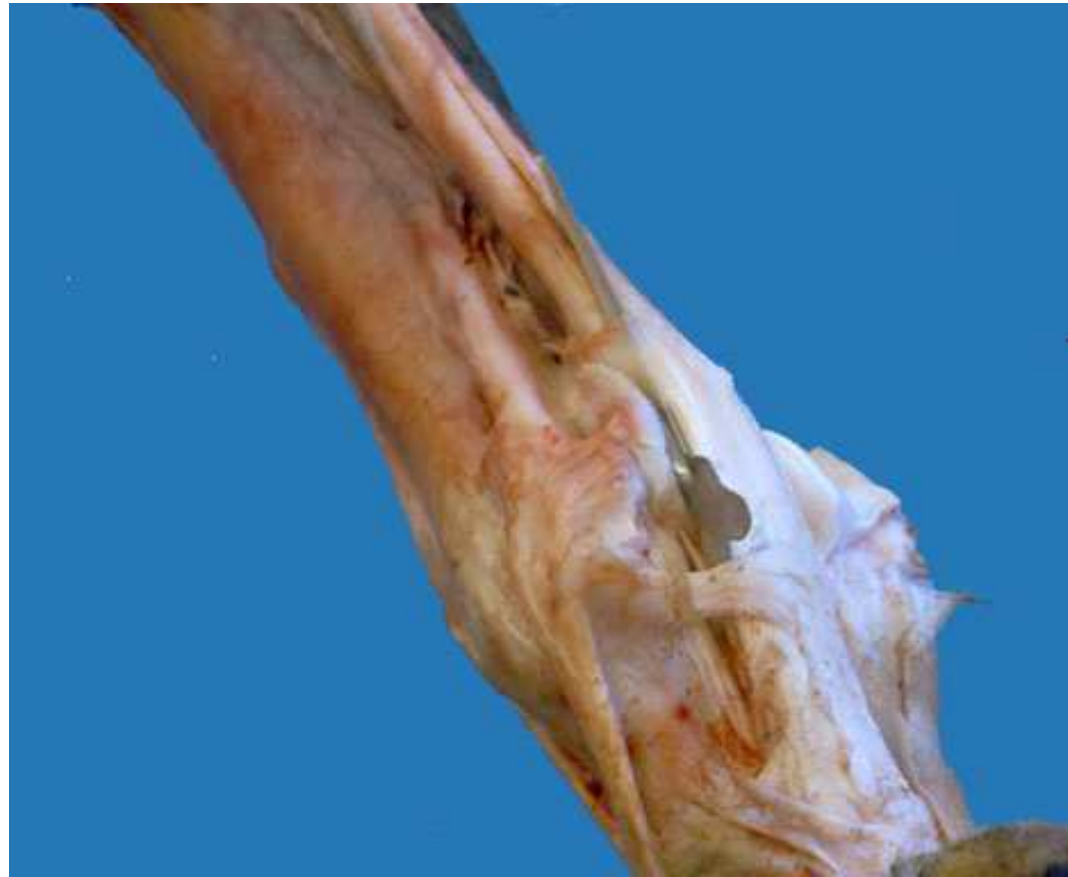

- Ligamentos sesamoideos distales



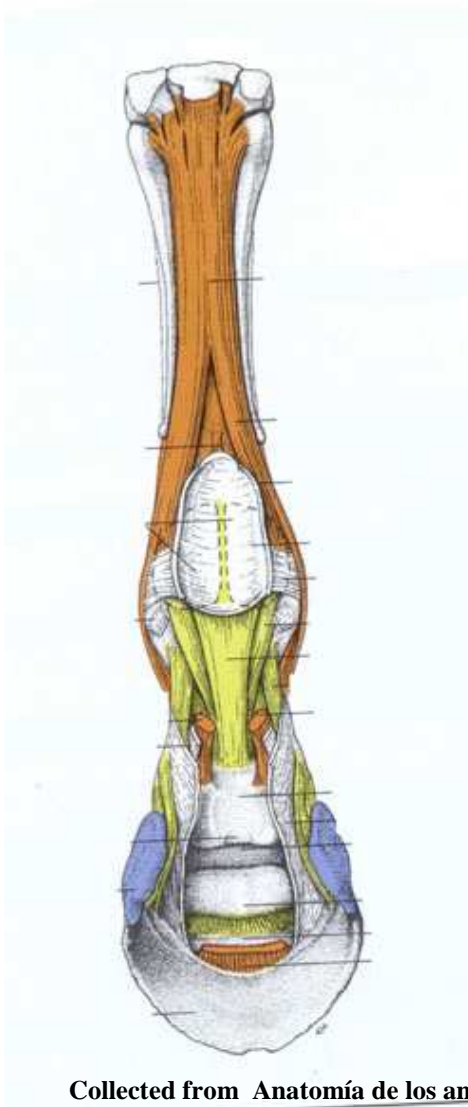

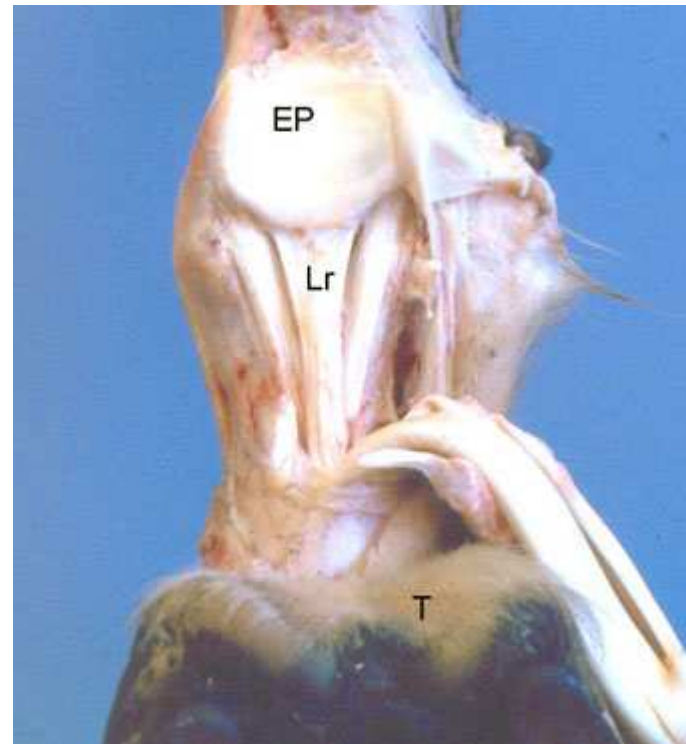

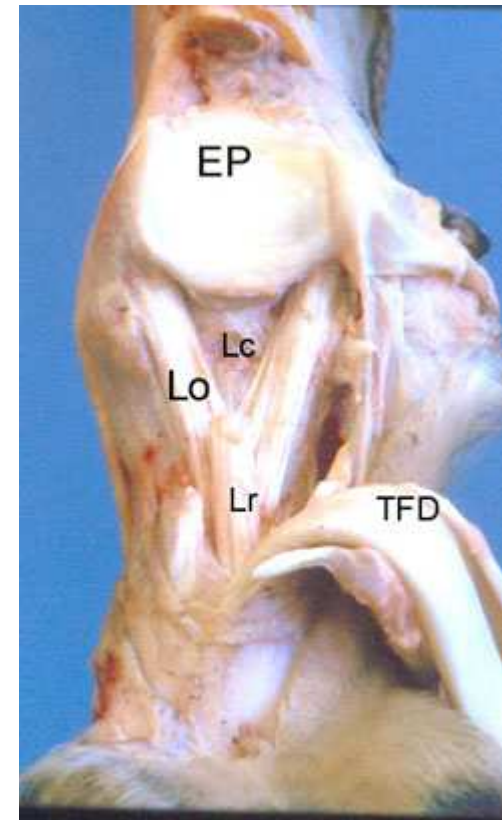

Collected from *Anatomía de los animales domésticos*. König-liebich. Panamericana

- **Recesos sinoviales**



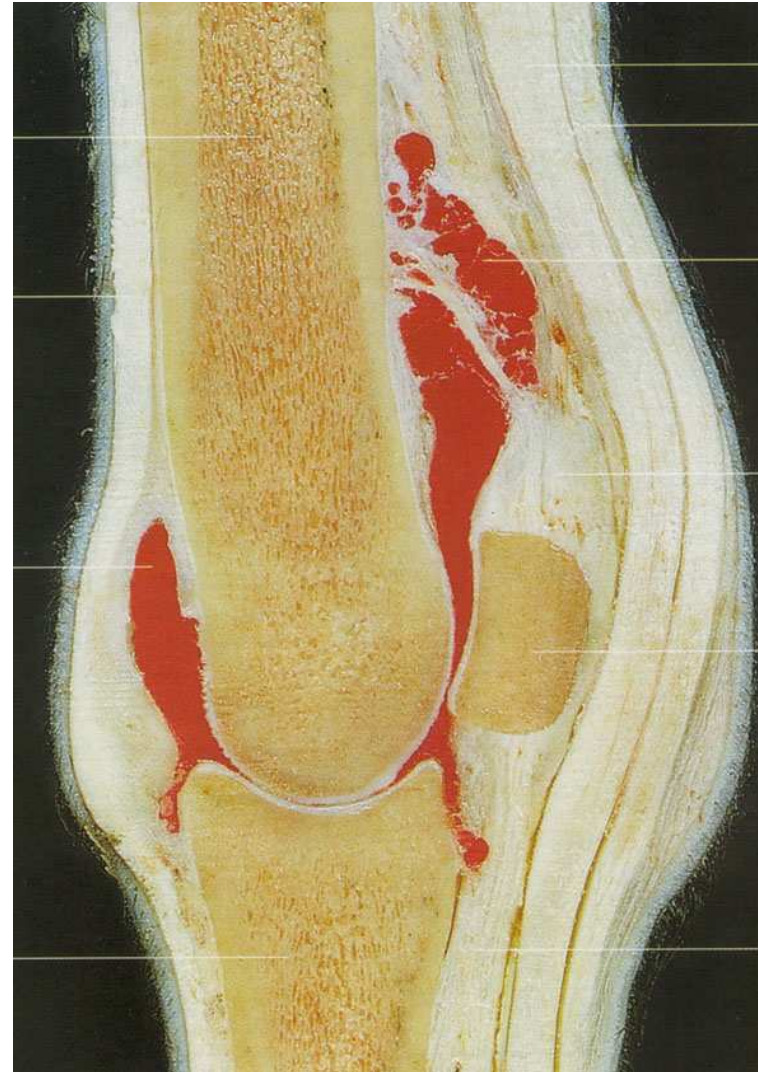

Collected from **Anatomía de los animales domésticos. König-liebich. Panamericana**